

Syrian Arab Republic
Damascus University
Faculty of Dentistry
Department of Oral Medicine



Patient Form

Patient's name:	Age:	Gender:
Occupation:		
Place of residence:		
Phone number:	National number:	
Form number:	Therapeutic group number:	

• **Characteristics of the current lesion:**

1. Location of the lesion:



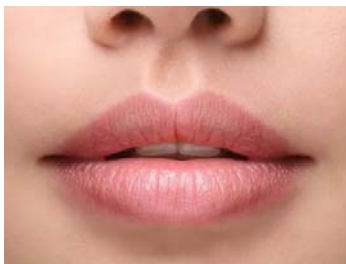

2. Possible causative agent:

Local tissue trauma - physical stress - emotional stress – fever-
bacterial injury - digestive disorder - exposure to the sun for a
long time - menstrual cycle (for females) - pregnancy (for
females) - other stimuli? – unknown

3. The number of lesions present:
4. Time since it appeared:
5. Have any previous treatments been applied to this lesion?

- Indexes:

1. Pain index, according to the Visual Analogue Scale (VAS):



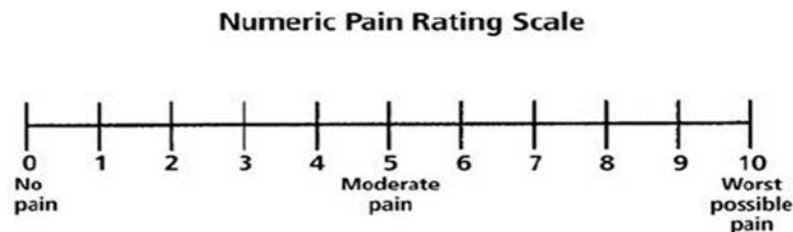

T0: Before taking any action in the first session.

T1: After applying the laser (activated or placebo) in the first session.

T2: The second session (after 48 hours) before applying the laser (activated or placebo).

T3: The second session after applying the laser (activated or placebo).

T4: Third session after 7 days.

- ✓ The day the patient noticed the complete disappearance of pain

2. Healing index:

- ✓ The day the crust fell off spontaneously.